# ARTICLE IN PRESS

PEDIATRIC DENTAL JOURNAL XXX (2018) 1-5



Available online at www.sciencedirect.com

# **Pediatric Dental Journal**

journal homepage: www.elsevier.com/locate/pdj



# **Case Report**

# Trichloroacetic Acid for localized juvenile spongiotic gingival hyperplasia: A case report with a novel treatment

# L. Moine\*, G. Gilligan

Oral Medicine Department, Dentistry Colleague, Universidad Nacional de Córdoba, Haya de la Torre SN, Córdoba Capital, PC 5000, Argentina

#### ARTICLE INFO

# Article history: Received 19 February 2018 Received in revised form 29 March 2018 Accepted 29 May 2018 Available online xxx

# Keywords: Localized juvenile spongiotic gingival hyperplasia Topical treatment Trichloroacetic Acid Gingival conditions

#### ABSTRACT

Introduction: Localized juvenile spongiotic gingival hyperplasia (LJSGH) was originally described by Darling and Chang as a rare gingival condition which involves youngs and young adults. A high recurrence rate was also described after excision.

Aim: The aim of this study is to report a case of a 13-years old male with a gingival mass diagnosed as LJSGH treated with a novel treatment based on topical applications of Trichloroacetic Acid (TA) after a conventional surgical treatment. TA could be a safe alternative and a non-invasive technique to treat lesions associated to LJSGH.

© 2018 Japanese Society of Pediatric Dentistry. Published by Elsevier Ltd. All rights reserved.

#### 1. Introduction

Localized juvenile spongiotic gingival hyperplasia (LJSGH) is a relative new entity, originally described by Darling (2007) and Chang (2008) [1,2]. Youngs and young adults are usually involved with a female predominance. The most classic clinical presentation is a unique red pedunculated overgrowth with an irregular surface affecting the anterior area of the maxillary gingiva [2].

Actually, there are no consensus about its ethiopatogenic aspects of this entity but the absence of response to the basic

periodontal treatment would indicate a poor relationship with the infection aetiology associated to dental plaque and calculus levels [3].

Most of the published histological descriptions agree on the presence of hyperplasia of the non-keratinized stratified squamous epithelium, intercellular edema and spongiosis of the spinus layer, and exocytosis of inflammatory cells [1–4].

Due to the lack of response of LJSGH to conventional periodontal therapy, surgical excision of the lesions with additional debridement of the associated teeth surface remains the treatment of choice [2,5]. However, a high recurrence rate

E-mail addresses: lore-moine@hotmail.com, lorena.moine@unc.edu.ar (L. Moine), ggilligan@unc.edu.ar (G. Gilligan). https://doi.org/10.1016/j.pdj.2018.05.003

0917-2394/© 2018 Japanese Society of Pediatric Dentistry. Published by Elsevier Ltd. All rights reserved.

Please cite this article in press as: Moine L, Gilligan G, Trichloroacetic Acid for localized juvenile spongiotic gingival hyperplasia: A case report with a novel treatment, Pediatric Dental Journal (2018), https://doi.org/10.1016/j.pdj.2018.05.003

<sup>\*</sup> Corresponding author.

after surgery was previously described [5,6]. The aim of this study is to report a clinical case of LJSGH treated with a novel treatment based on topical applications of Trichloroacetic Acid.

### 2. Case description

A 13-year-old white male was referred by his orthodontist for evaluation of a persistent gum mass. Intraoral examination revealed a hyperplastic growth of micropapillary appearance with a velvety red surface localized along the labial gingiva of the teeth 1.1 and 1.2. There was a discreet bleeding and no pain when touched. The patient presented inadequate oral hygiene with deposit of bacterial plaque on the dental surface and even after the basic periodontal treatment, the lesion did not improve its clinical appearance (Fig. 1). The lesion was surgically removed with electrocautery including the labial and palatine region of the lesion-involved teeth (Fig. 2). The histological findings exhibited a stratified squamous epithelium with acanthopapillomatosis, intracellular edema, noticeable spongiosis of the spinus layer and exocytosis of inflammatory cells. Along the connective tissue, vascular congestion and an inflammatory infiltrate could be noticed (Fig. 3). Considering the clinical aspect and the microscopical features from the case, the diagnosis of LJSGH was established.

9-months after the surgery, a different local scenario showed a recurrence of the disease (Fig. 4). The patient had begun the orthodontic treatment seven months ago and a poor oral hygiene was observed again. The clinical appearance was similar to the lesion which had been previously removed, but this time involving the palatine gingiva.

A 70% aqueous solution of Trichloroacetic Acid (TA) treatment protocol was carried out in agreement with his parents. One topical application per week was performed during a two-months period (Fig. 5). The good response to the topical treatment determined the end of the treatment earlier than planned. There was no evidence of recurrence in the subsequent controls. 3-months after treatment, there was no presence of signs of recurrence and the patient remains asymptomatic (Fig. 6).

## 3. Discussion

The small number of reports of this lesion, firstly described in 2007 [1] and 2008 [2] by Darling and Chang respectively, was related to misdiagnosis considering that condition could be wrongly diagnosed as other lesions with gingival involvement [6]. The differential diagnosis can therefore encompass a wide range of lesions such as pyogenic granuloma, peripheral giant cell granuloma and peripheral ossifying fibroma, squamous papilloma, condyloma acuminata, inflamed gingiva, vascular lesion, Wegener granulomatosis, foreign body reaction, etc [2,3,5].

Taking into account the etiological variability of the differential diagnoses just listed, it is substantially important to reach an accurate diagnosis in order to apply an adequate treatment for the condition. Most of last reports, have shown

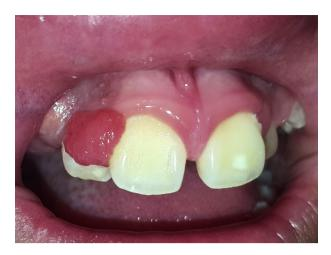

Fig. 1 — Hyperplastic painless growth with a velvety red and irregular surface localized along the labial gingiva of 1.1 and 1.2. It was evidenced a discreet bleeding when touched. It could be also observed deposit of bacterial plaque on the dental surface and inadequate oral hygiene. (For interpretation of the references to color/colour in this figure legend, the reader is referred to the Web version of this article.)

the election of surgical excision as the treatment of choice. However, there are other therapeutics choices based on the use of laser [5] and cryotherapy through an open system of liquid nitrogen spray [6]. In our case, the first lesion of LJSGH was surgically removed. Once the recurrence was confirmed and searching new challenging therapeutic approaches, we proposed the use of TA as a novel and non-invasive treatment.

TA was used in humans for the first time in 1926. It produces a denaturalization and destruction of the lesions due to chemical coagulation of the affected tissue [7]. Although TA is usually used to treat skin lesions, the application on the oral mucosa was described as a safe alternative in oral Human Papilloma Virus infections with a high rate of success and low morbidity. The main complication described is the presence of ulcerative lesions [8]. Regarding the therapeutic schemes, some authors recommended concentrations between 80 and 90% [8]. With the aim to treat post surgical recurrence, TA was carefully applied with a microbrush over the lesion one time per week on five separate occasions, showing marked improvement at each visit.

TA is a drug generally applied over the skin surface to treat skin warts with different concentrations (10% or 25%) [9] and other viral cutaneous infections such as Molluscum Contagiosum [10]. Nikalji et al., classified TA as a superficial peeling agent and described the possibility to cause itching, erythema, irritant contact dermatitis, and post-inflammatory hypergimentation. Activation of herpes viral infection was other adverse effect of TA presented by this author [11]. Although concentrations of TA for oral mucosa are higher than skin applications (it varies from 80 to 90%), there is limited evidence about TA toxicity during treatment of mucosal lesions. In this case, the patient only referred an

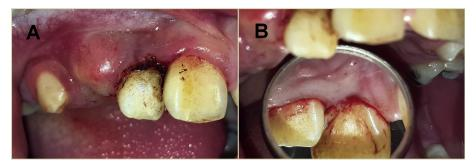

Fig. 2 — Surgical excision. A) Electrocautery of labial area of the teeth. The lesion was easily removed without any complications and a debridement was made among dental margins. B) Total removal of affected tissue compromised palatal gingival margin.

itching sensation during its application and no symptoms after the procedure. Once the acid reached the lesion surface during application, a white pseudomembrane developed due to superficial chemical coagulation (Fig. 5A). In order to eliminate TA residues that could affect adjacent tissues and

400 µm

Fig. 3 — The histological findings of LJSGH exhibited a stratified squamous epithelium with acanthopapillomatosis, noticeable intracellular edema, spongiosis of the spinus layer and exocytosis of inflammatory cells.

neutralize pH, a rinse with a mixture of water and bicarbonate was recommended [8]. TA ingestion is an extremely rare event and fortunately its absorption into the bloodstream is not significant. However, a form of acute poisoning could be manifested. Symptoms of burning mouth and pharynx, vomiting and diarrhoea with dark blood are typical of overdose [12].

Different authors have previously described successful application of TA in cases of warts, HPV-associated cervical lesions [13] or Focal Epithelial Hyperplasia (FEH) [14]. All these lesions are associated to HPV infection. Our case showed a marked improvement of lesions of LJSGH once there were treated with TA, suggesting that the response of the tissue to the drug could be associate with some viral origin. This relationship was previously reported by Chang who described a micropapillary architecture of LJSGH suggesting an association with HPV [2]. However, Argyris et al., reported the overexpression of p16 as a phenomenon caused by the intense inflammatory infiltration of the tissues rather than a HPV-mediated process as supported by the failure of find HPV-DNA in the majority of cases. The viral origin of LJSGH

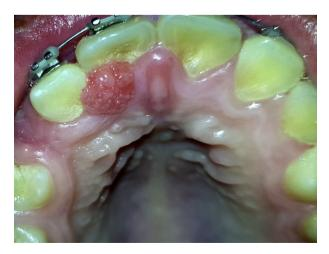

Fig. 4-9-months after local removal of the lesion, the recurrence was detected. The clinical aspect of the lesion was like the first presentation of the condition but this time only the palatine gingiva was involved.

### ARTICLE IN PRESS

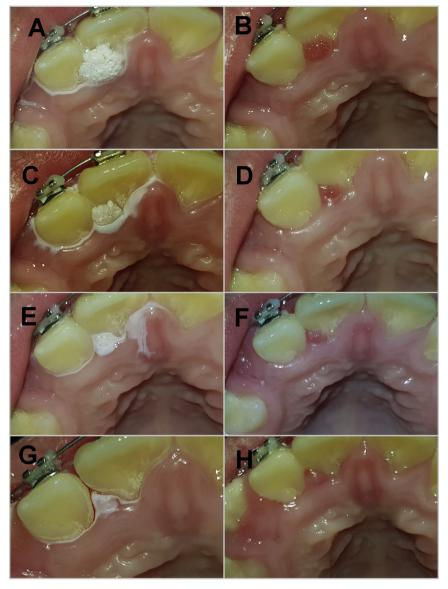

Fig. 5 – A) The first session of the application of topical TA. Seconds after the contact between the lesion surface and the acid, a pearly white pseudomembrane was formed evidencing the presence of the drug above the lesion. B—C) First control of TA application. It was observed a noticeable improvement and reduction of the size of the lesion. It was performed the second application of TA. D-E) Second control post-TA protocol with huge improvement two weeks after the begin of the treatment. F-G) Next application of TA and subsequent control. H) Current status. It is noticed the healthy appearance of the gingival tissue.

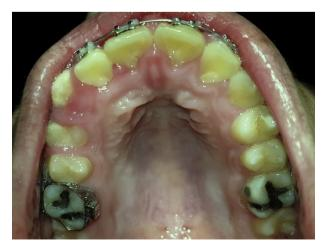

Fig. 6-3 months after treatment. No signs of recurrence were still evidenced.

remains unclear, therefore novel studies are needed to stablish more evidence on this aetiological association.

#### 4. Conclusion

Given the high rate of recurrence of this condition after surgical excision, TA is a novel and safe treatment for LJSGH. The use of TA in this case demonstrated a technique which offers many advantages: effortless application and manipulation, good tolerance in paediatric patients, low cost and non-invasive.

#### **Conflict of interest**

None declared.

Please cite this article in press as: Moine L, Gilligan G, Trichloroacetic Acid for localized juvenile spongiotic gingival hyperplasia: A case report with a novel treatment, Pediatric Dental Journal (2018), https://doi.org/10.1016/j.pdj.2018.05.003

# Acknowledgements

The authors would like to thank Dr Ruth Ferreyra, Oral Pathology Department, Dentistry College, Universidad Nacional de Córdoba for the support with the histopathological figures and Dr. Benjamin Martinez, Patología Oral, Universidad Mayor de Chile.

### Appendix A. Supplementary data

Supplementary data related to this article can be found at https://doi.org/10.1016/j.pdj.2018.05.003.

#### REFERENCES

- [1] Darling MR, Daley TD, Wilson A, Wysocki GP. Juvenile spongiotic gingivitis. J Periodontol 2007;78:1235—40. https:// doi.org/10.1902/jop.2007.060502.
- [2] Chang JYF, Kessler HP, Wright JM. Localized juvenile spongiotic gingival hyperplasia. Oral Surg Oral Med Oral Pathol Oral Radiol Endod 2008;106:411–8. https://doi.org/ 10.1016/j.tripleo.2008.04.024.
- [3] Allon I, Lammert KM, Iwase R, Spears R, Wright JM, Naidu A. Localized juvenile spongiotic gingival hyperplasia possibly originates from the junctional gingival epithelium-an immunohistochemical study. Histopathology 2016;68:549-55. https://doi.org/10.1111/his.12774.
- [4] Kalogirou E-M, Chatzidimitriou K, Tosios KI, Piperi EP, Sklavounou A. Localized juvenile spongiotic gingival hyperplasia: report of two cases. J Clin Pediatr Dent 2017;41:228–31. https://doi.org/10.17796/1053-4628-41.3.228.
- [5] Argyris PP, Nelson AC, Papanakou S, Merkourea S, Tosios KI, Koutlas IG. Localized juvenile spongiotic gingival hyperplasia

- featuring unusual p16INK4A labeling and negative human papillomavirus status by polymerase chain reaction. J Oral Pathol Med Off Publ Int Assoc Oral Pathol Am Acad Oral Pathol 2015;44:37–44. https://doi.org/10.1111/jop.12214.
- [6] Nogueira VKC, Fernandes D, Navarro CM, Giro EMA, de Almeida LY, León JE, et al. Cryotherapy for localized juvenile spongiotic gingival hyperplasia: preliminary findings on two cases. Int J Paediatr Dent 2017;27:231–5. https://doi.org/ 10.1111/ipd.12278.
- [7] Kopera D, Holubar K. Trichloroacetic acid in dermatology of 1911. Int J Dermatol 1998;37:205.
- [8] Harris Ricardo J, Carmona Lorduy M, Díaz Caballero A. Treatment of focal epithelial hyperplasia with trichloroacetic acid. Rev Clínica Periodoncia Implantol Rehabil Oral 2012;5:139–41. https://doi.org/10.4067/S0719-01072012000300008.
- [9] Cengiz FP, Emiroglu N. An open, comparative clinical study on the efficacy and safety of 10% trichloroacetic acid, 25% trichloroacetic acid and cryotherapy for verruca plana. Cutan Ocul Toxicol 2015;34:144–8. https://doi.org/10.3109/ 15569527.2014.924961.
- [10] Leung AKC, Barankin B, Hon KLE. Molluscum Contagiosum: an update. Recent Pat Inflamm Allergy Drug Discov 2017;11:22–31. https://doi.org/10.2174/ 1872213X11666170518114456.
- [11] Nikalji N, Godse K, Sakhiya J, Patil S, Nadkarni N. Complications of medium depth and deep chemical peels. J Cutan Aesthetic Surg 2012;5:254–60. https://doi.org/10.4103/ 0974-2077.104913.
- [12] Black ER. Trichloroacetic acid ingestion: self-harm attempt. Case Rep Psychiatr 2017:2017. https://doi.org/10.1155/2017/ 3701012.
- [13] Geisler S, Speiser S, Speiser L, Heinze G, Rosenthal A, Speiser P. Short-term efficacy of trichloroacetic acid in the treatment of cervical intraepithelial neoplasia. Obstet Gynecol 2016;127:353-9. https://doi.org/10.1097/ AOG.0000000000001244.
- [14] Mata M. Focal epithelial hyperplasia: report of four cases. Dermatol Venez 1996;34:29–32.